# A Case of Primary Plasmacytoma of Lymph Nodes

Young Hyo Lim, M. D., Su Kyoung Park, M.D., Ho Suk Oh, M.D., Jung Hye Choi, M.D., Myung Ju Ahn, M.D., Young Yul Lee, M.D. and In Soon Kim, M.D.

Department of Internal Medicine, Hanyang University College of Medicine, Seoul, Korea

Extramedullary plasmacytoma may originate in any organ, either as a primary tumor or as a facet of systemic multiple myeloma. These solid lesions most commonly affect the upper respiratory tract, gastrointestinal and urogenital tract, skin, and lung. Primary plasmacytoma of the lymph node is a rare hematologic neoplasm, which usually manifests as an enlargement of the cervical lymph nodes with no evidence of any other plasma cell dyscrasia. A 56-year-old man was admitted, due to the presence of multiple palpable masses in the right cervical and submandibular areas. Surgical resection revealed plasmacytoma of the lymph nodes. According to our full work-up, no evidence of the systemic involvement of plasma cell dyscrasia was discovered and thus, the diagnosis of primary plasmacytoma of the lymph node was made. Radiotherapy was administered, and the remnant mass was reduced substantially, to 1×2 cm in size. The patient was scheduled to be monitored by a PET CT scan, as well as by a neck CT scan.

Key Words : Plasmacytoma, Lymph nodes, Paraproteinemias

# INTRODUCTION

Extramedullary plasmacytoma is a rare form of plasma cell dyscrasia, and represents  $1.6 \sim 4\%$  of all plasma cell tumors<sup>1, 2)</sup>. Extramedullary manifestations of plasma cell dyscrasias may be initially observed in any organ, either as a primary tumor or as a facet of systemic multiple myeloma. These solid lesions most commonly affect the upper respiratory tract, including the nasal cavity, sinuses, oropharynx, salivary glands, and larynx (representing 80% of the reported cases), followed by the gastrointestinal and urogenital tracts, skin, and lung<sup>3-5)</sup>. Most lymph node plasmacytomas are attributable to metastasis from multiple myeloma, or other extramedullary plasmacytomas. Primary lymph node plasmacytoma is quite rare, and represents 2% of all extramedullary plasmacytomas, and only 0.08% of all plasma cell malignant neoplasms<sup>1)</sup>. There have been fewer than 20 reported cases worldwide<sup>6)</sup>. There have been no case reports as yet in Korea. We report a case of primary lymph node plasmacytoma, and include a brief review of the literature.

# CASE REPORT

A 56-year-old man was admitted to the otorhinolaryngology department, complaining of multiple palpable masses in the right cervical and submandibular areas, which slowly progressed in size during the past 8 years. The patient had neither any remarkable past medical history, nor a family history relevant to such a complaint. On physical examination, no palpable lymph nodes or masses in any other area of the body were noted. Initial laboratory values revealed mild anemia (Hb 11.6 g/dL), but normal leukocyte and platelet counts. Blood urea nitrogen (BUN), creatinine, calcium, inorganic phosphate, aspartate aminotransferase (AST), alanine aminotransferase (ALT), and serum electrolyte levels were found to be normal. Serum albumin was 3.3 g/dL, and total protein was 8.9 g/dL. There were no abnormalities on the routine urine analysis. Neck and paranasal sinus computed tomography (CT) scans were conducted as part of an evaluation for surgical resection. Numerous enlarged lymph nodes were found to be

<sup>•</sup> Received : November 24, 2004

Accepted : December 22, 2004

Correspondence to : In Soon Kim, M.D., Department of Internal Medicine Hanyang University Hospital, 17, Sungdong-gu, Hangdang-dong Seoul, 133-792, Korea Tel : 82-2-2290-8333, Fax : 82-2-2298-9183, E-mail : kimis@hanyang.ac.kr

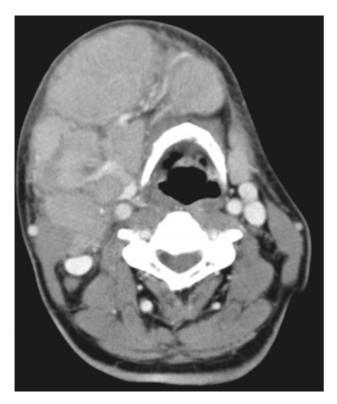

Figure 1. Neck and PNS CT scans reveal that numerous enlarged lymph nodes had conglomerated in the right submental and submandibular areas, and that the right internal jugular vein was severely compressed by multiple enlarged lymph nodes.

conglomerated in the right submental and submandibular areas (level II, III, IV, V). The largest of these measured about  $6.7 \times$ 4.7 cm, and the right internal jugular vein was appeared to have been severely compressed by multiple enlarged lymph nodes. The tonsil, salivary gland, paranasal sinus, and nasal cavity yielded no abnormal findings (Figure 1). The patient underwent surgery for the removal of the masses, but some small remnant masses persisted. Upon the gross examination of the removed lymph nodes, multiple grayish-white masses were seen, ranging from 2.5×1.8×1.5 cm to 6.5×5×4.5 cm in dimensions. Upon sectioning of the lymph nodes, the cut surfaces were grayish-white with focal hemorrhaging (Figure 2). Histologically, the masses were composed of dense and diffuse infiltrations of atypical plasma cells, with a few residual atrophic lymphoid follicles. These secreted immunoglobulin (Lambda positive) aggregates with extensive amyloid deposits (Congo Red positive, Lambda positive/Kappa negative) in both the stroma and blood vessel walls (Figure 3A - 3C). After the operation, the patient was transferred to the hemato-oncologic department, for further evaluation and treatment. A full work-up was conducted in order to ascertain whether there was any other evidence of plasma cell dyscrasia. Serum and urine protein electrophoresis (PEP) and immunoelectrophoresis (IEP) were also conducted.



Figure 2. The cut surface of the masses were grayish white with focal hemorrhaging.

Serum PEP revealed an M-spike in the gamma region, and serum IEP revealed abnormal arcs against anti-IgG and anti-Lambda antisera (Figure 4A, 4B), but urine PEP was not performed due to the small amount of available protein, and urine IEP revealed no abnormal arcs. The ß2-microglobulin level was found to be normal (1.6 mg/L), and no osteolytic lesions were noted on the skeletal evaluation, which included a skull series. Rouleux formations were seen on the peripheral blood smear. However, bone marrow aspiration and biopsy from the iliac crest revealed trilineage elements of normal hematopoiesis, as well as no evidence of plasma cell dyscrasia. Accordingly, the patient was diagnosed with primary lymph node plasmacytoma, and was treated via radiotherapy (total dose of 50 Gy in 25 fractions). The residual mass is about 1×2 cm sized, so we are planning to monitor the patient with PET CT scans, as well as a neck CT, in order to assess the viability of the remaining mass.

### DISCUSSION

Most patients with plasma cell neoplasia exhibit a generalized disease upon diagnosis. However, a minority (<5%) of these present either with a single bone lesion (solitary bone plasmacytoma, SBP) or, less commonly, with a soft tissue mass (extramedullary plasmacytoma, SEP)<sup>71</sup>. Primary plasmacytoma of the lymph nodes is quite rare. In order to diagnose primary plasmacytoma of the lymph nodes, there must be no evidence of plasma cell proliferation elsewhere, and also no associated malignant lymphoma components<sup>71</sup>. The case reported here

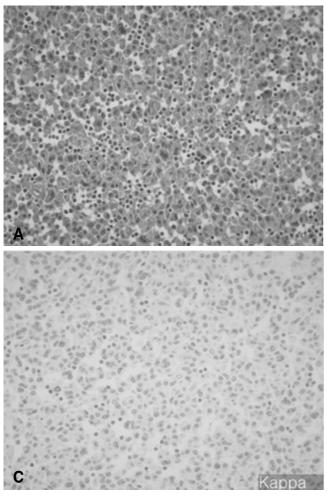

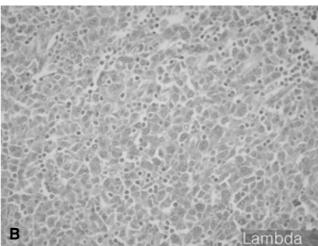

Figure 3. Microscopic study revealed dense and diffuse infiltrations of atypical plasma cells, with a few residual atrophic lymphoid follicles (A, H&E,  $\times 100$ ). Immunoglobulin (Lambda positive/Kappa negative) aggregates with extensive amyloid deposits in the stroma and blood vessel walls (B, C).

was a patient who exhibited a neck mass which revealed, histologically, monoclonal plasma cells in the lymph nodes. However, bone marrow aspiration and biopsies and skeletal studies revealed no evidence of plasma cell proliferation. Also, no evidence of plasma cell dyscrasia involving the upper respiratory tract with the paranasal sinus was detected on the paranasal sinus CT scan. Histologically, primary lymph node plasmacytoma needs to be differentiated from MALT (mucosa-associated lymphoid tissue) type low-grade lymphoma<sup>8</sup>. MALT type low-grade lymphoma is characterized by the benign reactive proliferation of lymphoid follicles around malignant cells, and is also distinguished by its characteristic lymphoepithelial lesions. In this case, the fact that there were no such findings, and that the lymph node, histologically, revealed only immature or plasmablastic plasma cells, made it possible to differentiate it from MALT type low-grade lymphoma. Primary lymph node plasmacytoma is a rare hematologic neoplasm, which normally manifests as an enlargement of the cervical lymph nodes. Also, the lymph node is normally replaced by mature plasma cells<sup>8)</sup>. Solitary extramedullary plasmacytomas

are highly radiosensitive tumors, and with even moderate doses of radiotherapy, local control rates have been reported to be as high as  $80 \sim 100\%^{9-11}$ . Due to the small number of patient cases and low local failure rates associated with this condition, the dose-response relationship remains unclear. However, the optimal radiation dose appears to be somewhere within in the range of 40-50 Gy71. Tumors of less than 5 cm in diameter have an excellent chance of being locally controlled with doses of radiation in the region of 40 Gy in 20 fractions, whereas there is a higher risk of local failure when dealing with tumors greater than 5 cm in diameter, which require a higher dose, somewhere in the region of 50 Gy in 25 fractions<sup>7, 11-13)</sup>. Surgery is not generally required for diagnosis. Radical surgery is not normally indicated for curative therapy, as the tumors are generally highly radiosensitive, and the majority of patients can be cured by radiotherapy<sup>//</sup>. In our patient, the tumor size was greater than 5 cm. Therefore, we removed the masses surgically, both for cosmetic reasons and histological diagnosis. After surgically removing the bulky masses, we administered 50 Gy of radiation in 25 fractions for curative therapy. Very rarely, primary lymph

#### 186 The Korean Journal of Internal Medicine: Vol. 20, No. 2, June, 2005

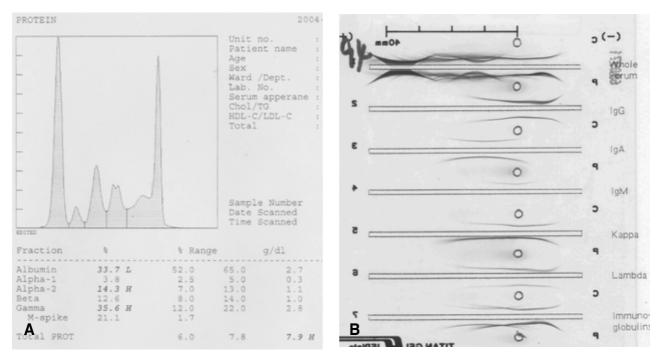

Figure 4. Serum PEP revealed an M-spike in the gamma region (A). Serum IEP revealed abnormal arcs against anti-IgG and anti-Lambda antisera (B).

node plasmacytoma as associated with focal amyloid depositions<sup>8)</sup>. In this case, the plasmacytoma secreted immunoglobulin (Lambda +) aggregates, as extensive amyloid deposits (Congored +, Lambda +/Kappa -) in both the stroma and blood vessel walls. Primary lymph node plasmacytoma may present as disseminated lymphadenopathy, but does not progress to multiple myeloma. The survival time associated with this condition is significantly longer than that of patients with multiple myeloma<sup>8)</sup>. However, in our case, the patient's tumor was composed of multiple, bulky masses, and continuous follow-up remains necessary.

# REFERENCES

- Woodruff RK, Whittle JM, Malpas JS. Solitary plasmacytoma: I. extramedullary soft tissue plasmacytoma. Cancer 43:2340–2343, 1979
- Pantelidou D, Tsatalas C, Margaritis D, Karayiannakis AJ, Kaloutsi V, Spanoudakis E, Katsilieris I, Chatzipaschalis E, Sivridis E, Bourikas G. *Extramedullary plasmacytoma: report of two cases with uncommon presentation. Ann Hematol* 84:188–191, 2005
- Alexiou C, Kau RJ, Dietzfelbinger H, Kremer M, Spiess JC, Schratzenstaller B, Arnold W. Extramedullary plasmacytoma: tumor occurrence and therapeutic concepts. Cancer 85:2305–2314, 1999
- Wiltshaw E. The natural history of extramedullary plasmacytoma and its relation to solitary myeloma of bone and myelomatosis. Medicine

55:217-238, 1976

- Galieni P, Cavo M, Pulsoni A, Avvisati G, Bigazzi C, Neri S, Caliceti U, Benni M, Ronconi S, Lauria F. *Clinical outcome of extramedullary plasmacytoma. Haematologica* 85:47–51, 2000
- 6) Lin BT, Weiss LM. Primary plasmacytoma of lymph nodes. Hum Pathol 28:1083-1090, 1997
- 7) Soutar R, Lucraft H, Jackson G, Reece A, Bird J, Low E, Samson D. Guidelines on the diagnosis and management of solitary plasmacytoma of bone and solitary extramedullary plasmacytoma. Br J Haematol 124:717–726, 2004
- Menke DM, Horny HP, Griesser H, Tiemann M, Katzmann JA, Kaiserling E, Parwaresch R, Kyle RA. Primary lymph node plasmacytomas (plasmacytic lymphomas). Am J Clin Pathol 115:119–126, 2001
- Mayr NA, Wen BC, Hussey DH, Burns CP, Staples JJ, Doornbos JF, Vigliotti AP. The role of radiation therapy in the treatment of solitary plasmacytomas. Radiother Oncol 17:293–303, 1990
- Bolek TW, Marcus RB, Mendenhall NP. Solitary plasmacytoma of bone and soft tissue. Int J Radiat Oncol Biol Phys 36:329–333, 1996
- Jyothirmayi R, Gangadharan VP, Nair MK, Rajan B. Radiotherapy in the treatment of solitary plasmacytoma. Br J Radiol 70:511–516, 1997
- 12) Tsang RW, Gospodarowicz MK, Pintilie M, Bezjak A, Wells W, Hodgson DC, Stewart AK. Solitary plasmacytoma treated with radiotherapy: impact of tumor size on outcome. Int J Radiat Oncol Biol Phys 50:113–120, 2001
- Holland J, Trenkner DA, Wasserman TH, Fineberg B. Plasmacytoma: treatment results and conversion to myeloma. Cancer 69:1513–1517, 1992