A Patient with Primary Squamous Cell Carcinoma of the Thyroid Intermingled with Follicular Thyroid Carcinoma that Remains Alive more than 8 Years after Diagnosis

Tae Sik Jung, M.D., Young Lyun Oh, M.D.², Young-Ki Min, M.D., Myung-Shik Lee, M.D., Moon-Kyu Lee, M.D., Kwang-Won Kim, M.D. and Jae Hoon Chung, M.D

Division of Endocrinology and Metabolism, Department of Medicine, Department of Pathology² Samsung Medical Center, Sungkyunkwan University School of Medicine, Seoul, Korea

Primary squamous cell carcinoma of the thyroid is an extremely rare tumor with a highly aggressive clinical course. We report here on a patient with primary squamous cell carcinoma of the thyroid who remains alive more than 8 years after diagnosis. A 56-year-old man presented with a hoarse voice and a rapidly progressing mass on the right side of the thyroid gland. The patient underwent a total thyroidectomy without neck lymph node dissection. Histopathologic findings revealed primary squamous cell carcinoma combined with follicular carcinoma of the thyroid. The tumors metastasized to the cervical lymph nodes, thoracic spine and lung. He underwent 5000 rads of adjuvant radiotherapy to the neck. TSH suppressive therapy with L-thyroxine was administered alone rather than radioactive iodine therapy or chemotherapy. The patient's clinical course has been remarkable over the first 7 years; he has remained stable except for a transient paraplegia due to nerve compression. The patient underwent colectomy for the diagnosis of a colon cancer. Recent evaluation has revealed a new lesion in the lung; this was diagnosed as metastatic follicular carcinoma originating from the thyroid. High dose radioactive iodine therapy was administered, and he remains alive in stable condition.

Key Words : Squamous cell carcinoma, Adenocarcinoma, Follicular, Thyroid neoplasm

INTRODUCTION

Primary squamous cell carcinoma of the thyroid is an extremely rare tumor that accounts for less than 1% of all primary thyroid carcinomas¹⁻³⁾. The disease is usually detected in patients in the age range of 50 to 70 years at the time of presentation^{4, 5)}. and shows no sex predilection^{1, 6)}. A normal thyroid has no squamous cells; however, a diseased thyroid may contain them. Primary squamous cell carcinoma of the thyroid may develop from squamous metaplasia of the follicular epithelium in a variety of pathologic conditions, such as, other differentiated carcinomas of the thyroid^{1, 6, 9-14)}. Thyroid

carcinoma commonly presents as sudden enlargement of a neck mass with associated pressure symptoms. At presentation, tumors have usually invaded adjacent tissues and lymph nodes or have metastasized more widely. Primary squamous cell carcinoma of the thyroid is considered a lethal tumor, with an aggressive course similar to that of anaplastic thyroid carcinoma. The median survival of patients with this diagnosis is usually less than one year. To date, there are only three cases reported of patients remaining alive more than six years after diagnosis⁵. We report here on a patient with primary squamous cell carcinoma of the thyroid who remains alive more than 8 years after diagnosis.

[•] Received : July 14, 2005

[•] Accepted : August 16, 2005

Correspondence to : Jae Hoon Chung, M.D., Division of Endocrinology and Metabolism, Department of Medicine, Samsung Medical Center, Sungkyunkwan University School of Medicine, 50 Ilwon-Dong, Gangnam-Gu, Seoul 135-710, Korea Tel : 82-2-3410-3434, Fax : 82-2-3410-3849, E-mail : jhchung@smc.samsung.co.kr

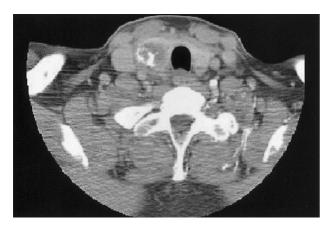

Figure 1. Neck CT showing a low attenuated, calcified mass with a maximum diameter of 3 cm in the right lobe of the thyroid gland.

CASE REPORT

A 56-year-old man presented with a hoarse voice and a rapidly progressive mass on the right side of his thyroid gland that had developed over the previous three months. He had no clinical symptoms related to thyroid dysfunction. There was no history of radiation exposure to the neck and no family history of thyroid cancer. Five years earlier, he had been diagnosed with a carcinoid tumor in the left lobe of the lung by percutaneous biopsy at another hospital; the patient has been asymptomatic throughout the prior five-year period.

A physical examination revealed a hard, non-tender mass with a maximum transverse diameter of 3 cm on the right side of the thyroid gland. Palpable lymphadenopathy was absent in the cervical and supraclavicular area, and a laryngoscopic examination showed no abnormal findings from the oral cavity to the larynx. Laboratory examination showed a serum TSH level of 3.22 mU/L (reference range $0.30 \sim 5.00$), T3 1.66 nmol/L (0.92~2.78), T4 78 nmol/L (58~140), anti-thyroglobulin antibody 1 U/mL (0~100), anti-microsomal antibody 1 U/mL (0~100), and thyroglobulin 170.1 ng/mL (0 \sim 25). There were no abnormal findings on the hematologic and biochemical laboratory tests. Neck computed tomography (CT) showed a low attenuated, calcified mass with a maximum diameter of 3 cm on the right side of the thyroid gland (Figure 1). An ultrasonography-guided fine needle aspiration and cytology (FNAC) showed a small number of benign follicular cells without atypical cells. Chest X-ray and CT showed a 1 cm sized nodule in the upper lingular segment of the left lung; this nodule was previously diagnosed as a carcinoid, and was noted to have decreased in size. However, three small nodules were newly detected in the left lower lobe of the lung by comparison with prior films (Figure 2). The new nodules noted in the left lower lobe of the lung were diagnosed as follicular neoplasm by FNAC.

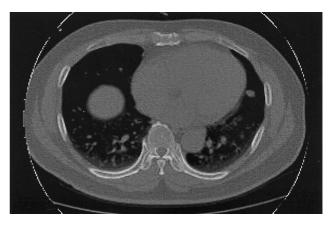

Figure 2. On chest CT, three small nodules were newly detected in the left lower lobe of the lung. These new nodules were diagnosed as a follicular neoplasm by fine needle aspiration and cytology.

The patient underwent a total thyroidectomy without neck lymph node dissection for the presumed diagnosis of follicular thyroid carcinoma with lung metastasis. However, the histopathologic evaluation revealed a well-differentiated squamous cell carcinoma 3 cm by 3 cm in size in conjunction with follicular carcinoma (Figure 3A). Intermingled and transitional zones of squamous cell carcinoma and follicular carcinoma were present. The tumor was confined to the thyroid gland with internal necrosis and dystrophic calcification. Immunohisto-chemical staining for cytokeratin 19 was strongly positive for squamous cell carcinoma and negative for follicular carcinoma (Figure 3B). Immunohistochemical staining for thyroglobulin and thyroid transcription factor-1 (TTF-1); was positive for follicular carcinoma (Figure 3C, 3D).

Two weeks after surgery, a ¹⁸F-FDG whole body positron emission tomography (PET) was performed and abnormal uptake was identified in a right submandibular lymph node, bilateral jugulodigastric lymph nodes, T7 spine, and lingular segment of the left upper lung; these findings favored the presence of a malignancy. Magnetic resonance imaging (MRI) also demonstrated a Bull's eye lesion with slight enhancement at the T7 vertebral body, suggesting metastasis (Figure 4A). Metastatic squamous cell carcinoma was excluded by laryngoscopy, esophagogastroscopy, abdominal ultrasonography, neck and chest CT, and whole body PET. The patient underwent 5000 rads of adjuvant radiotherapy to the neck postoperatively. Considering the poor prognosis for patients with primary squamous cell carcinoma of the thyroid, we did not pursue a further work-up or aggressive treatment. The patient was treated with TSH suppressive therapy with 200 µg of L-thyroxine only.

Three years later, lower extremity paraplegia suddenly

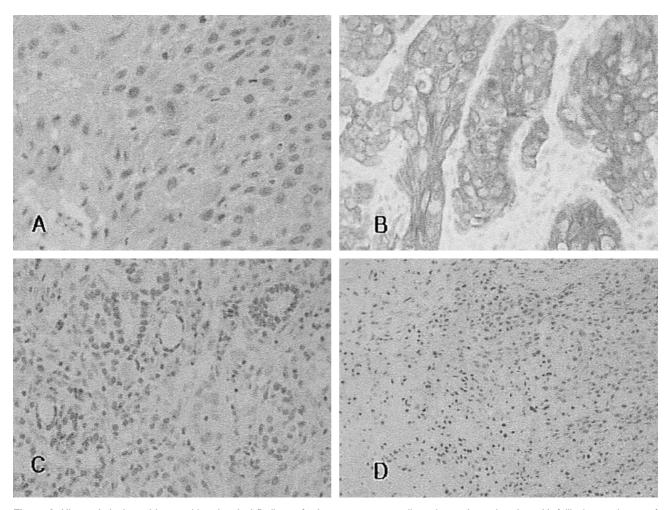

Figure 3. Histopathologic and immunohistochemical findings of primary squamous cell carcinoma in conjunction with follicular carcinoma of the thyroid. (A) \times 400, hematoxylin and eosin stained section of a squamous cell carcinoma, (B) \times 400, cytokeratin 19-positive section of a squamous cell carcinoma, (C) \times 200, TTF-1-positive section of a follicular carcinoma intermingled with a TTF-1-negative section of a squamous cell carcinoma.

developed after the patient had a fall. The thoracic spine MRI demonstrated a metastatic lesion with a compression fracture and an epidural mass formation at the T7 spine, and other newly appeared metastatic lesions on T1, T4, T5, T6 and T8 (Figure 4B). These lesions were treated with external radiotherapy. The patient seemed to have almost completely recovered from paraplegia after radiotherapy. At that time, a chest X-ray showed that the pre-existing nodules noted in the left lower lobe of the lung had increased in size, and that multiple nodules were newly present in the right upper lobe of the lung. Serum thyroglobulin levels were increased to 423.2 ng/mL on T4 suppression therapy.

Seven years later, colon cancer was detected. A preoperative chest CT showed multiple new nodules in the left lower lobe of the lung. Percutaneous biopsy directed to a new nodule in the left lower lobe of the lung was undertaken, and histopathologic findings revealed metastatic follicular carcinoma originating from the thyroid. High dose radioactive iodine therapy was administered after the patient underwent colectomy for colon cancer. At that time, the serum thyroglobulin level was 530.7 ng/mL and the anti-thyroglobulin antibody titer was 1 U/mL on the T4 suppression therapy. The patient now remains alive in satisfactory condition more than eight years after being diagnosed with primary squamous cell carcinoma of the thyroid. Recently, his serum thyroglobulin level had increased to 1164 ng/mL on T4 suppression therapy.

DISCUSSION

Primary squamous cell carcinoma of the thyroid has a remarkably aggressive clinical course, and median survival is usually less than one year. To date, approximately 130 cases of primary squamous cell carcinoma of the thyroid have been

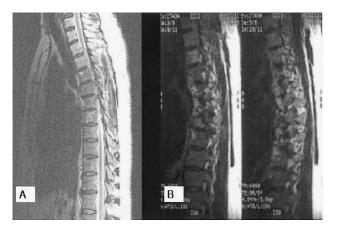

Figure 4. (A) Spine MRI demonstrating the 'Bull's eye' lesion with slight enhancement at T7, suggesting metastasis in February 1998. (B) The metastatic lesion with compression fracture and epidural mass formation on T7 and other newly identified metastatic lesions at T1, T4, T5, T6 and T8 spines were detected on spine MRI in November 2000.

reported in the English literature^{1-6, 9-14)}. In Korea, nine patients with primary squamous cell carcinoma of the thyroid have been reported¹⁵⁻²²⁾. Of these reported patients, only three have survived more than six years after diagnosis⁵. Cook et al. reported 16 patients with primary squamous cell carcinoma of the thyroid who underwent thyroidectomy between 1936 and 1997. Among these, a 69-year-old woman lived for 16 years after the initial diagnosis. In addition, a 78-year-old and a 55-year-old woman died from heart failure 6 and 21 years after diagnosis, respectively. All reported patients had undergone complete tumor excision and had received 60 Gy of external radiotherapy to the neck. The squamous cells of squamous cell carcinoma have no affinity for iodine as they do not possess intracellular TSH receptors¹¹⁾. and thus, radioactive iodine and TSH suppression therapy have little impact on its clinical course^{6, 9, 10)}. Most primary squamous cell carcinomas of the thyroid recur postoperatively and complete tumor excision is the only curative modality; although external radiation therapy to the neck likely has a role as postoperative adjuvant therapy^{5, 9)}.

In the present case, a thyroid tumor had already metastasized to the adjacent cervical lymph nodes, lung, and spine at diagnosis. However, the clinical course was indolent and thus differed from that of classical squamous cell carcinoma previously reported. Seven years later after diagnosis, a lung biopsy revealed that the lung lesion was a metastatic follicular carcinoma originating from the thyroid. In view of this slow progression, we believe that the primary thyroid squamous cell carcinoma had been completely excised at thyroidectomy, and that the metastatic lesions were follicular carcinomas from the thyroid; however, only the lung lesion was found to be metastatic follicular carcinoma.

Metastatic thyroid carcinoma accounts for only $0.05 \sim 3.9\%$ of all malignant thyroid tumors^{23, 24)}, and usually originates from the direct invasion of laryngeal, tracheal or esophageal carcinoma, or as a result of distant metastasis from hypernephroma, breast, lung or gastrointestinal tract carcinoma^{23, 25, 26)}. In the present case, the possibility of metastatic squamous cell carcinoma was excluded by laryngoscopy, esophagogastroscopy, abdominal ultrasonography, neck and chest CT, and whole body PET.

The thyroid gland does not usually contain squamous epithelium. Thus, it is not clear how a squamous cell carcinoma develops within the thyroid. One theory proposes that squamous cells are derived from various embryonic remnants, such as, the thyroglossal duct structures, thymic epithelium, and ultimobranchial remnants²⁷⁻²⁹⁾. However, an alternative theory is more commonly accepted. This suggests that squamous metaplasia occurs in the follicular epithelium as a result of chronic inflammation or scarring in the thyroid; this squamous metaplasia facilitates the development of squamous cell carcinoma in affected epithelium^{1, 6, 9-14)}. Sahoo et al. reported two cases of primary squamous cell carcinoma of the thyroid that stained positive for thyroglobulin; this suggested that squamous cell carcinoma of the thyroid might originate from the follicular epithelium of the thyroid. However, no other cases of squamous cell carcinoma of the thyroid, staining positive for thyroglobulin, have been reported (including the present case). Occasionally, primary squamous cell carcinoma of the thyroid occurs in association with other thyroid diseases such as adenomatous goiter, Hashimoto's thyroiditis, papillary carcinoma, follicular carcinoma, medullary carcinoma and anaplastic carcinoma^{3, 9, 30, 31)}. These findings, and those of our case, support the latter theory, i.e., that squamous metaplasia and carcinoma develop in a thyroid with underlying disease.

In thyroid cancers, immunohistochemical staining for cytokeratin 19 has been found to be strongly and diffusely expressed in papillary carcinoma of the thyroid³²⁾ as well as in squamous cell carcinoma; however, it is infrequently expressed in follicular carcinoma¹⁴⁾. TTF-1 is a tissue-specific transcription factor expressed in thyroid follicular cells, that is thought to contribute to the maintenance of a differentiated phenotype³³⁾. Immunohistochemical staining for TTF-1 and thyroglobulin are usually expressed in normal thyroid tissues and well-differentiated carcinoma. However, TTF-1 and thyroglobulin are not expressed in undifferentiated carcinoma³⁴⁾. The immunohisto-chemical staining identified in our patient showed typical findings consistent with the diagnosis of squamous cell and follicular cell carcinoma.

Additional pathology important for consideration as part of the differential diagnosis of primary squamous cell carcinoma of the thyroid include: squamous metaplasia and CASTLE (carcinoma showing thymus-like differentiation)¹⁴⁾. If squamous metaplasia is

severe, or occurs in association with another thyroid malignancy, pathologists may have difficulty differentiating it from squamous cell carcinoma^{8, 10}. CASTLE is a thymic carcinoma found within the thyroid and frequently has squamous differentiation, as first described in 1985³⁵. The clinical behavior of this condition is usually mild, and recurrence after surgery is less frequent than that of squamous cell carcinoma³⁶.

Three experienced pathologists in our hospital reviewed and discussed this pathology several times over the eight years of follow up of this patient. The diagnosis was doubted because of the patient's good clinical course despite the usual aggressive nature of squamous cell carcinoma. However, the pathologists continue to agree with the diagnosis of squamous cell carcinoma of the thyroid different from squamous metaplasia or CASTLE.

We report a case of primary squamous cell carcinoma of the thyroid combined with follicular thyroid carcinoma; the patient remains alive and stable more than eight years after diagnosis.

REFERENCES

- Goldman RL. Primary squamous cell carcinoma of the thyroid gland: report of a case and review of the literature. Am Surg 30:247–252, 1964
- Simpson WJ, McKinney SE. Canadian survey of thyroid cancer. Can Med Assoc J 132:925–931, 1985
- Korovin GS, Kuriloff DB, Cho HT, Sobol SM. Squamous cell carcinoma of the thyroid: a diagnostic dilemma. Ann Otol Rhinol Laryngol 98:59–65, 1989
- 4) Prakash A, Kukreti SC, Sharma MP. Primary squamous cell carcinoma of the thyroid gland. Int Surg 50:538-541, 1968
- 5) Cook AM, Vini L, Harmer C. Squamous cell carcinoma of the thyroid: outcome of treatment in 16 patients. Eur J Surg Oncol 25:606–609, 1999
- Harada T, Shimaoka K, Yakumaru K, Ito K. Squamous cell carcinoma of the thyroid gland: transition from adenocarcinoma. J Surg Oncol 19:36-43, 1982
- 7) Klinck GH, Menk KF. Squamous cells in the human thyroid. Mil Surg 109:406-414, 1951
- 8) Bullock WK, Hummer GJ, Kahler JE. Squamous metaplasia of the thyroid gland. Cancer 5:966–974, 1952
- Segal K, Sidi J, Abraham A, Konichezky M, Ben-Bassat M. Pure squamous cell carcinoma and mixed adenosquamous cell carcinoma of the thyroid gland. Head Neck Surg 6:1035–1042, 1984
- Shimaoka K, Tsukada Y. Squamous cell carcinomas and adenosquamous carcinomas originating from the thyroid gland. Cancer 46:1833–1842, 1980
- 11) Sahoo M, Bal CS, Bhatnagar D. *Primary squamous-cell carcinoma* of the thyroid gland: new evidence in support of follicular epithelial cell origin. Diagn Cytopathol 27:227–231, 2002
- Huang TY, Assor D. Primary squamous cell carcinoma of the thyroid gland: a report of four cases. Am J Clin Pathol 55:93–98, 1971

- LiVolsi VA, Merino MJ. Squamous cells in the human thyroid gland. Am J Surg Pathol 2:133–140, 1978
- 14) Lam KY, Lo CY, Liu MC. Primary squamous cell carcinoma of the thyroid gland: an entity with aggressive clinical behaviour and distinctive cytokeratin expression profiles. Histopathology 39:279–286, 2001
- 15) Bae KI, Kim KH, Yang SY, Lee SH, Kwon SK, Jung SJ. A case of primary squamous cell carcinoma of the thyroid gland. J Korean Soc Endocrinol 20:84–89, 2005
- 16) Lee KW, Park SY, Lee SK, Chung YS, Kim HM, Jin YM, Kim YJ, Hong EK, Chae BN, Lim HY. *Two cases with squamous cell carcinoma of the thyroid gland. J Korean Soc Endocrinol 13:446–452, 1998*
- 17) Tae K, Lee HS, Park JS, Jang SJ. A case of primary squamous cell carcinoma of the thyroid gland. Korean J Otolaryngol Head Neck Surg 41:952–955, 1998
- 18) Yoon IJ, Park ES, Yoo JH. Fine needle aspiration cytology of squamous cell carcinoma of the thyroid: report of a case. Korean J Cytopathol 8:57–61, 1997
- 19) Son HI, Suh KS. Fine needle aspiration cytology of mixed squamous cell carcinoma and papillary carcinoma in thyroid: a case report. Korean J Cytopathol 2:127–133, 1991
- 20) Choi HS, Cho JI, Kong SC, Youn JS, Choi JJ, Paik SJ. A case of squamous cell carcinoma of the thyroid gland. Korean J Otolaryngol Head Neck Surg 39:896–900, 1996
- 21) Kim JK, Chang HK. Primary squamous cell carcinoma of the thyroid. Korean J Head Neck Oncol 10:225-228, 1994
- 22) Kim MD, Chung JK, Kim BK, Lee HK, Koh CS, Lee MH, Park SH, Chi JG. A case of primary squamous cell carcinoma of the thyroid gland. Korean J Intern Med 22:79–83, 1980
- Wychulis AR, Beahrs OH, Woolner LB. Metastasis of carcinoma to the thyroid gland. Ann Surg 160:169–177, 1964
- 24) Mortensen J, Woolner LB, Bennett WA. Secondary malignant tumors of the thyroid gland. Cancer 9:306–309, 1956
- 25) Kampsen EB, Jager N, Max MH. Squamous cell carcinoma of the thyroid: a report of two cases. J Surg Oncol 9:567–578, 1977
- 26) Elliott RH Jr, Frantz VK. Metastatic carcinoma masquerading as primary thyroid cancer: a report of authors' 14 cases. Ann Surg 151:551–561, 1960
- 27) Harach HR. Thyroid follicles with acid mucins in man: a second kind of follicles? Cell Tissue Res 242:211–215, 1985
- 28) Harach HR. Solid cell nests of the thyroid. J Pathol 155:191-200, 1988
- 29) Vollenweider I, Hedinger C. Solid cell nests (SCN) in Hashimoto's thyroiditis. Virchows Arch A Pathol Anat Histopathol 412:357–363, 1988
- 30) Chaudhary RK, Barnes EL, Myers EN. Squamous cell carcinoma arising in Hashimoto's thyroiditis. Head Neck 16:582–585, 1994
- Simpson WJ, Carruthers J. Squamous cell carcinoma of the thyroid gland. Am J Surg 156:44–46, 1988
- 32) Fonseca E, Nesland JM, Hoie J, Sobrinho-Simoes M. Pattern of expression of intermediate cytokeratin filaments in the thyroid gland: an immunohistochemical study of simple and stratified epithelial-type cytokeratins. Virchows Arch 430:239–245, 1997
- 33) Fabbro D, di Loreto C, Beltrami CA, Belfiore A, di Lauro R, Damante G. Expression of thyroid-specific transcription factors

TTF-1 and PAX-8 in human thyroid neoplasms. Cancer Res 54:4744-4749, 1994

- 34) Miettinen M, Franssila KO. Variable expression of keratins and nearly uniform lack of thyroid transcription factor 1 in thyroid anaplastic carcinoma. Hum Pathol 31:1139–1145, 2000
- 35) Miyauchi A, Kuma K, Matsuzuka F, Matsubayashi S, Kobayashi A,

Tamai H, Katayama S. Intrathyroidal epithelial thymoma: an entity distinct from squamous cell carcinoma of the thyroid. World J Surg 9:128–135, 1985

36) Attaran SY, Omrani GH, Tavangar SM. Lymphoepithelial-like intrathyroidal thymic carcinoma with foci of squamous differentiation. APMIS 104:419–423, 1996