кјім≁

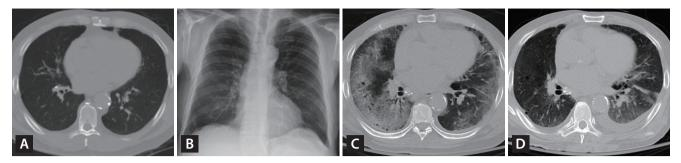

Supplementary Figure 5. Radiologic findings of patient #6 before and after coronavirus disease 2019 (COVID-19) vaccination (first dose of ChAdOx1 nCoV-19 vaccine). (A) Ten months prior to onset. (B) Three months prior to onset. (C) COVID-19 vaccine-related pneumonitis (CV-P). (D) Two months after CV-P.