- A** Sick sinus syndrome
 - 73 years old female
 - Syncope with 7 seconds sinus pause
 - PPM implantation



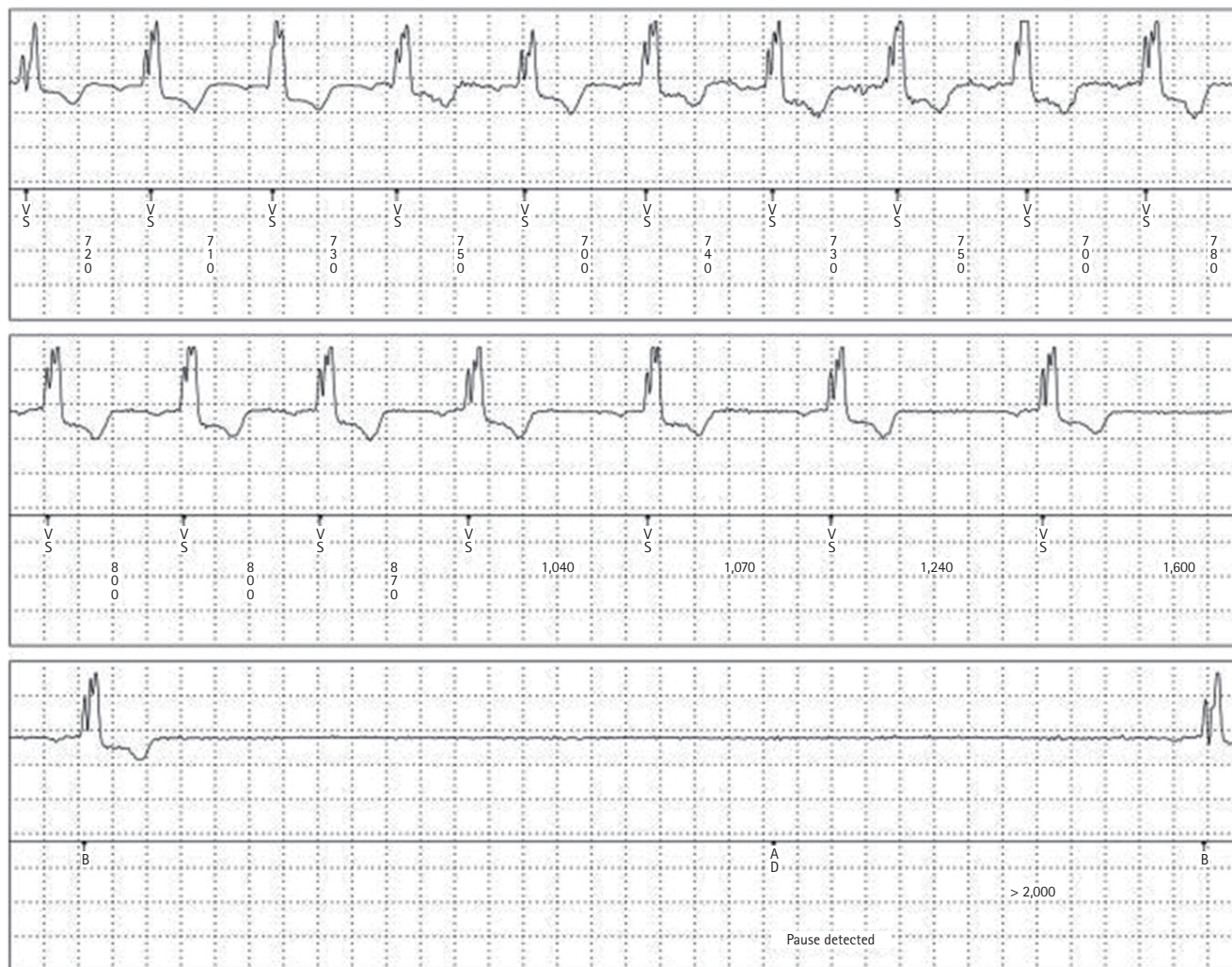

Supplementary Figure 1. Representative cases in patients with unexplained syncope. (A) Sick sinus syndrome. (B) AV block. (C) Ventricular tachycardia. AV, atrioventricular; PPM, permanent pacemaker; ICD, implantable cardiac defibrillator.

- B** AV block
 - 68 years old male
 - Syncope with high degree AV block (8 seconds pause)
 - PPM implantation



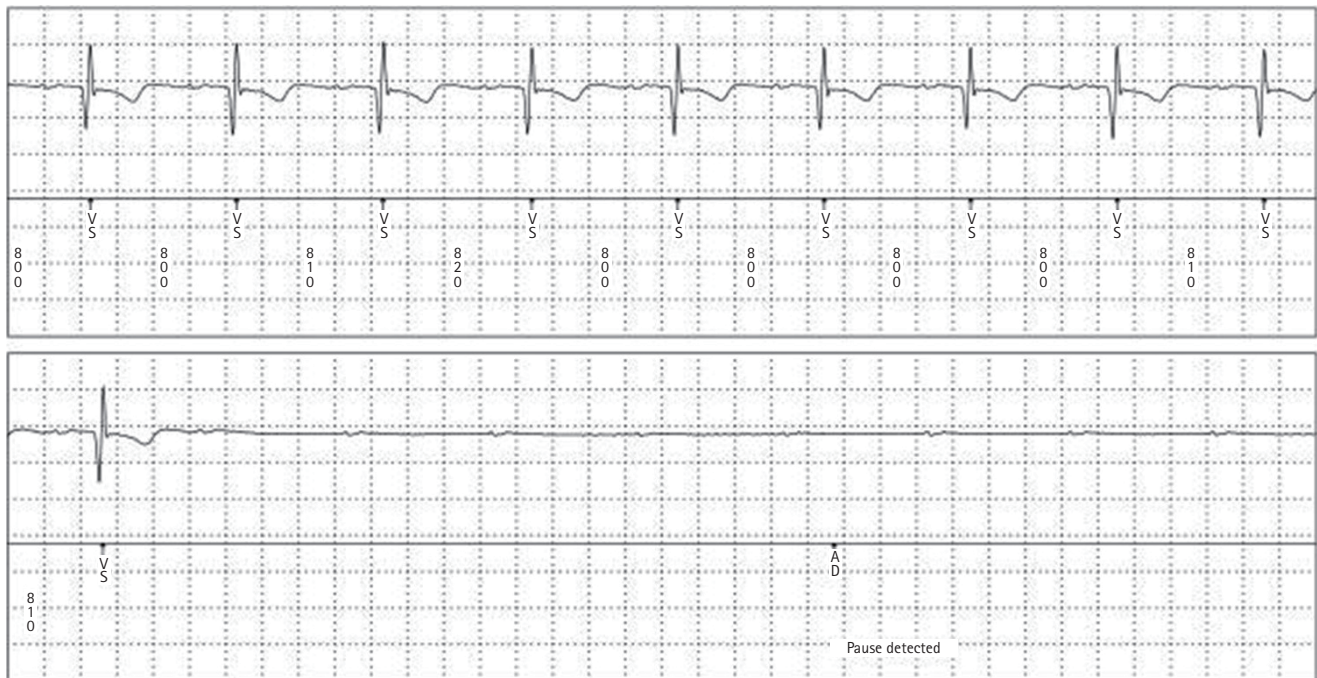

Supplementary Figure 1. Continued.



Ventricular tachycardia

- 59 years old male
- Syncope with sustained ventricular tachycardia
- ICD implantation



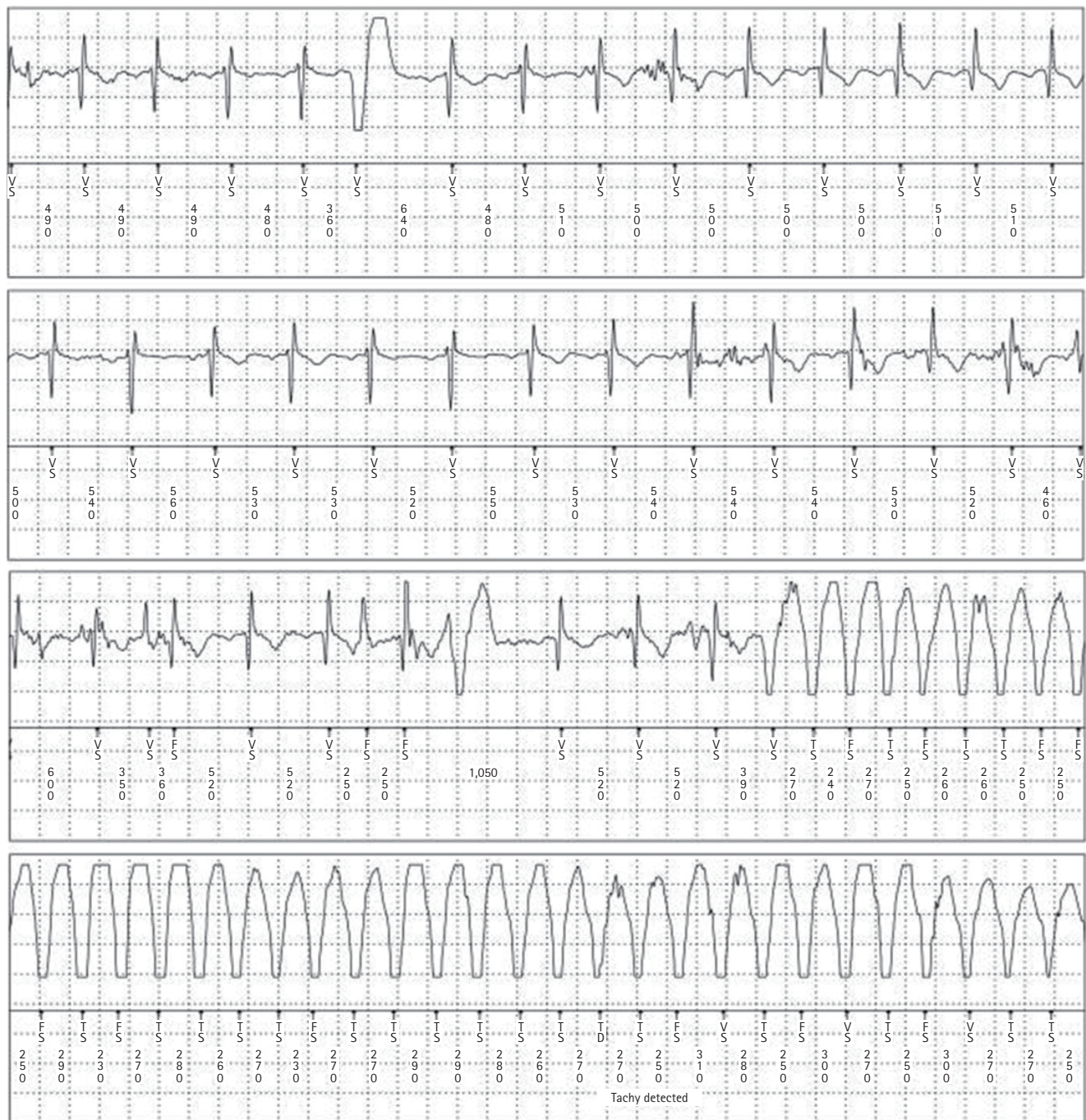

Supplementary Figure 1. Continued.